Structural brain differences in monozygotic twins discordant for ADHD

Dorret I Boomsma¹, Dennis van 't Ent¹, Richard D Todd², James J Hudziak³, Hanne Lehn¹, Eske M Derks¹, Niels M van Strien¹, Martina van Belzen⁴, Dick J Verltman⁵, Eco JC de Geus¹

1 Dept Biological Psychology, Vrije Universiteit, Amsterdam; 2 Dept Psychiatry, Washington University School of Medicine, St. Louis; 3 Dept Psychiatry, University of Vermont, Burlington; 4 Dept Clinical and Human Genetics, VU Medical Center, Amsterdam; 5 Dept Psychiatry & Clinical PET Centre, VU Medical Center, Amsterdam

Introduction

Anatomical studies have indicated volume reductions in several brain areas of ADHD subjects. We evaluated the extent to which these might be mediated by genetic and/or external environmental influences.

A: the contribution of genetic factors was studied by comparing monozygotic (MZ) twin pairs who were ADHD concordant with pairs in which both twins were unaffected. ADHD is heritable, thus differences in brain volumes between these groups are likely of genetic origin.

B: environmental influences were assessed by comparing brains of MZ pairs discordant for ADHD, in which one twin was affected and the other unaffected. MZ twins are genetically identical. ADHD within pair discordance is likely to arise from different environmental exposure.

Methods

Attention problem (AP) T-scores (defined separately for boys and girls) were available for 6150 MZ twin pairs, from The Netherlands Twin Register. At least two AP ratings from the Child Behaviour Checklist (CBCL4/18) had to be available at ages 7, 10, and/or 12. Three groups were selected and successfully completed an MRI session:

1: affected concordant (3 pairs; 15.0 ± 2.4 yrs) : both twins high on AP 2: unaffected concordant (17 pairs; 15.1 ± 1.1 yrs): both twins low on AP 3: discordant (5 pairs: 14.2 ± 1.8 yrs): one twin low, and co-twin high

AP high: a T-score above 60 at all times, with at least one above 65. AP low : a T-score below 55 at all times.

In each twin, 3 whole brain MR scans (1.5 T) were collected. Local changes in grav matter (GM) volume were assessed using Voxel Based Morphometry (VBM). Data were compared between affected and unaffected concordant pairs by one-way ANOVA and between AP discordant pairs by paired T-test. Individual voxel p-value threshold was p < 0.0005, with minimal cluster size of 2000 voxels.

Results

A: affected versus unaffected concordant pairs

Global GM volume: no difference

Regional GM volume (VBM results):

- reduced GM (fig1: top)
- 1: midline parietal
- 2: right temporoparietal
- 3: right orbitofrontal

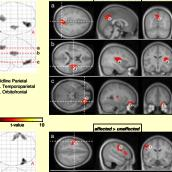

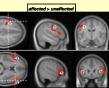

Fig. 1: Parametric t maps, projected on MR sections, showing regional gray matter volume decreases (top) and increases (bottom) in the affected relative to the unaffected concordant twins.

increased GM (fig 1: bottom)

1: left motor

2: left ventral PFC

3: right ventral PFC.

B: affected versus unaffected discordant MZs

Global GM volume: reduced in the affected child in 4 of the 5 pairs

Regional GM volume (VBM):

- reduced GM (fig2: top)
- 1: right parietal
- 2: right occipitotemporal
- 3: midline occipital
- 4: left anterior temporal
- 5. left ventral PFC

increased GM (fig 2: bottom) 1: right frontal

- 2: left frontal
- 3: right dorsal PFC
- 4: left anterior cingulate
- 5: right anterior cingulate

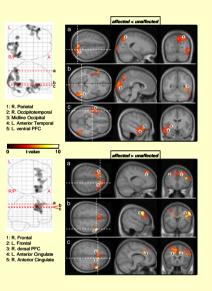

Fig. 2: Regional gray matter decreases (top) and increases (bottom) in the affected versus unaffected discordant twins.

Conclusions

Different brain regions emerged in the comparison of affected and unaffected pairs relative to the comparison of affected and unaffected subjects in discordant pairs. This suggests that genetic and environmental pathways might be different: the cognitive problems in ADHD with a genetic origin reflect a different anatomical substrate compared to ADHD with an environmental origin.

In ADHD likely of genetic origin, GM volume reductions were observed in midline parietal and right temporoparietal areas associated with attention and motor processing. A reduction in orbitofrontal cortex may relate to emotional instability and impulsivity symptoms in ADHD.

In environmentally mediated ADHD, GM reductions in midline occipital, right parietal and right occipitotemporal areas point to involvement of the visual processing and attention system. Reductions of left ventral prefrontal and anterior temporal cortices indicate possible impairment of the action-attentional network subserving attentional focus and behavioral inhibition.

Our finding of frontal GM increases with ADHD in both concordant and discordant comparisons appears to contrast with earlier studies. However, earlier results predominantly relied on measures of global frontal cortex volume. Our study compared regional ADHD related brain changes on a voxel by voxel basis.